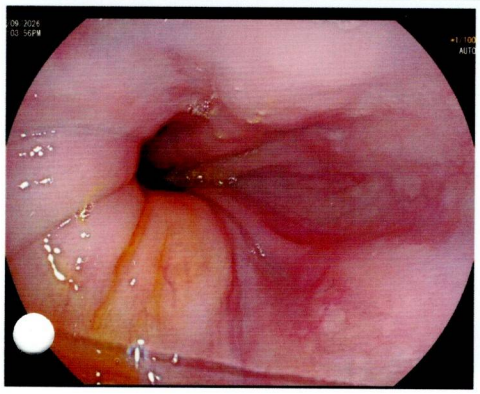
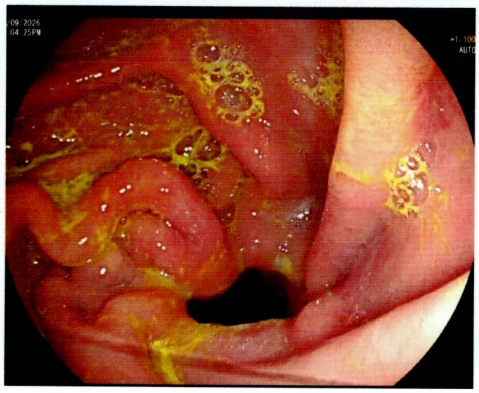
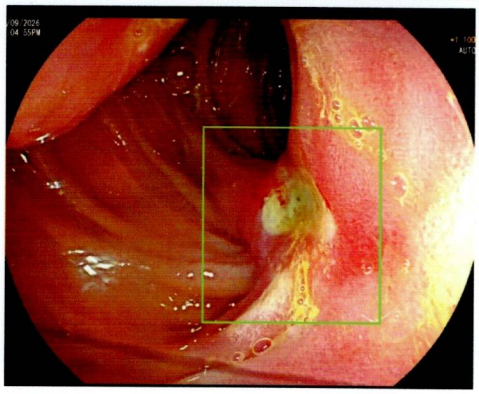
Apollo Imperial HOSPITALS

Zakir Hossain Road, Pahartali, Chattogram - 4202

Identity No.	IHL1037895	**Visit Date**	09 September, 2026
Patient Name	M MOHSIN CHOWDHURY	**Age / Sex**	59 / Male
History	N/A	**Instrument**	N/A
Referrer	DR. A.T.M.MOHIUDDIN CHOWDHURY. FACP; MBBS; MD(Gastroenterology)	**Bed**	OPD

ENDOSCOPIC PROCEDURE REPORT

Procedure : UPPER GI ENDOSCOPY + RUT

Indication : N/A

Medication : ANAESTHESIA: Dr. MADINATUL AREFIN

FINDINGS:

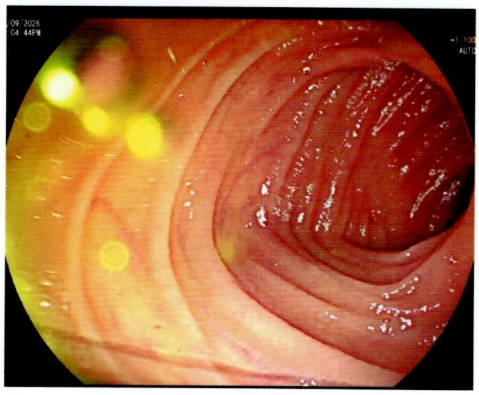
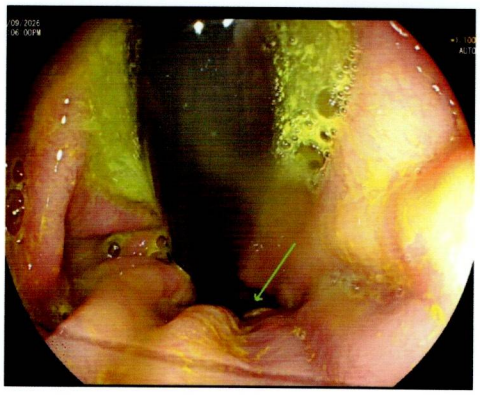
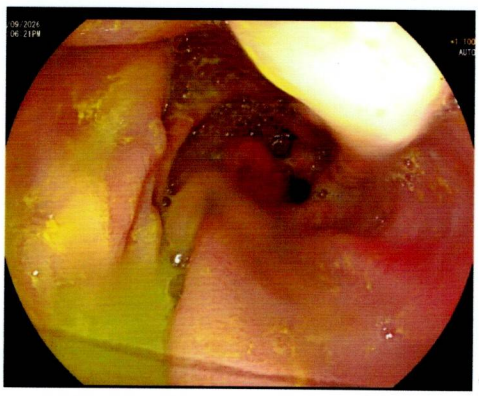
- ***Esophagus:-***

Esophageal lumen, peristalsis, and vasculatures appear normal. Upper and the lower esophageal sphinters are normal in position. Bile content noted.

- ***Stomach:-***

Partial gastrectomy status.
Huge collection of bile noed. Fundus-body seen normal. Hiatuis hernia seen.
The bulb is absent. Large chronic white base ulcer noted just bellow anastomosis margin. Rest of the duodenum seen normal.

- **RUT for HP: Positive ++**

COMMENTS: Chronic duodenal ulcer with post gastrectomy state.
Bile reflux disease.
Hiatus hernia (Hill's grade-IV).

Dr. A. T. M Mohiuddin Chowdhury
Consultant, Gastroenterology
Apollo- Imperial Hospitals